QBank UOBCOM

Quizzes of Radiology
Group C

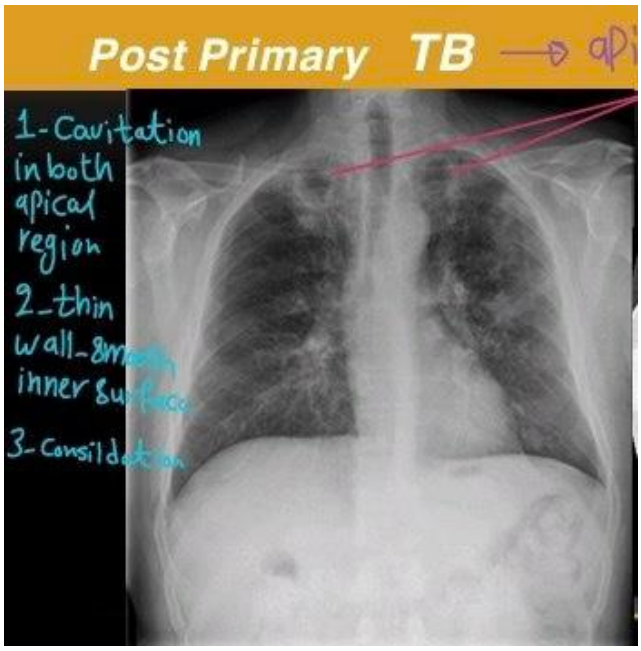
Quiz one Group C1

Mention three differential diagnosis for lung cavities

Ans./

- Lung abscess
- Post-primary TB
- Cavitating neoplasm

Quiz two Group C2



Q/ Name the modality ?
Finding ?
Diagnosis?

QBank UOBCOM

Quiz of Radiology
TBL 1
Group B

Group B1

Q1/ Mention the main factors determine the technical quality of chest x ray?

Q2/ What is the checklist of hilum of the lung?

Q3/ Mention the differential diagnosis of Solitary pulmonary nodule.

Group B2

Q/ What are normal radiological finding of hilum ?

Ans./ Size : they are both same level
Shape : concave
Density: same Density
Position: the left hilum is higher than the right or they are at same level in small population but they never the right higher than left

QBank UOBCOM

Quizzes of Radiology
Group D

Quiz one Group D1

Q1/ Mention the main factors determine the technical quality of chest x ray.

Q2/ What is the importance of silhouette sign?

Q3/ Mention the features (signs) of consolidation on chest x-ray.

Q4/ What are the characters of normal hilum?

Answers of Quiz one:

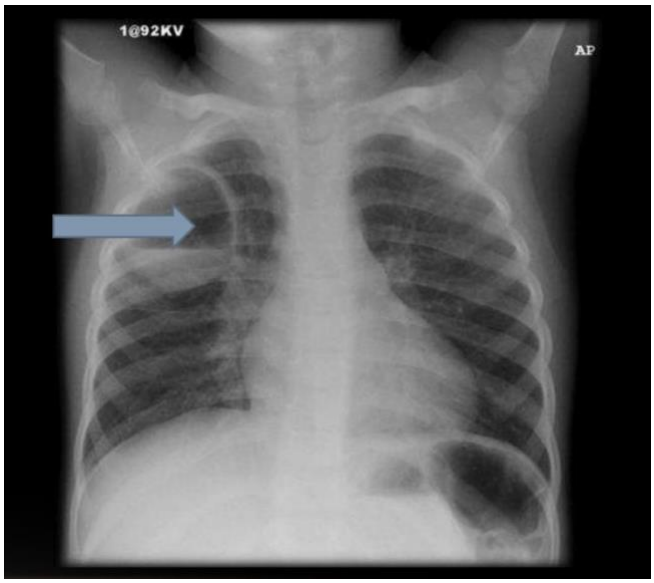
Q1/ -Inspiration
-Centering
-Penetration

Q2/ For Dx & localization of the consolidation in lungs.

Q3/ -ill-defined or well defined pulmonary shadow.
-Air-bronchogram.
-NO volume loss.

Note : please check the answers.

Quiz two Group D2



Q/ Name the modality ?
Finding ?
Diagnosis?

QBank UOBCOM

Quizzes of Radiology of 94 batch

Quiz one

Q1/ Name the structures that form the pulmonary hilum.

Q2/ In RT sided tension hydrothorax (massive pleural effusion) mediastinal shifted to RT side. True OR False

Q3/ What are the features of retrostenal goiter on frontal Chest x ray.

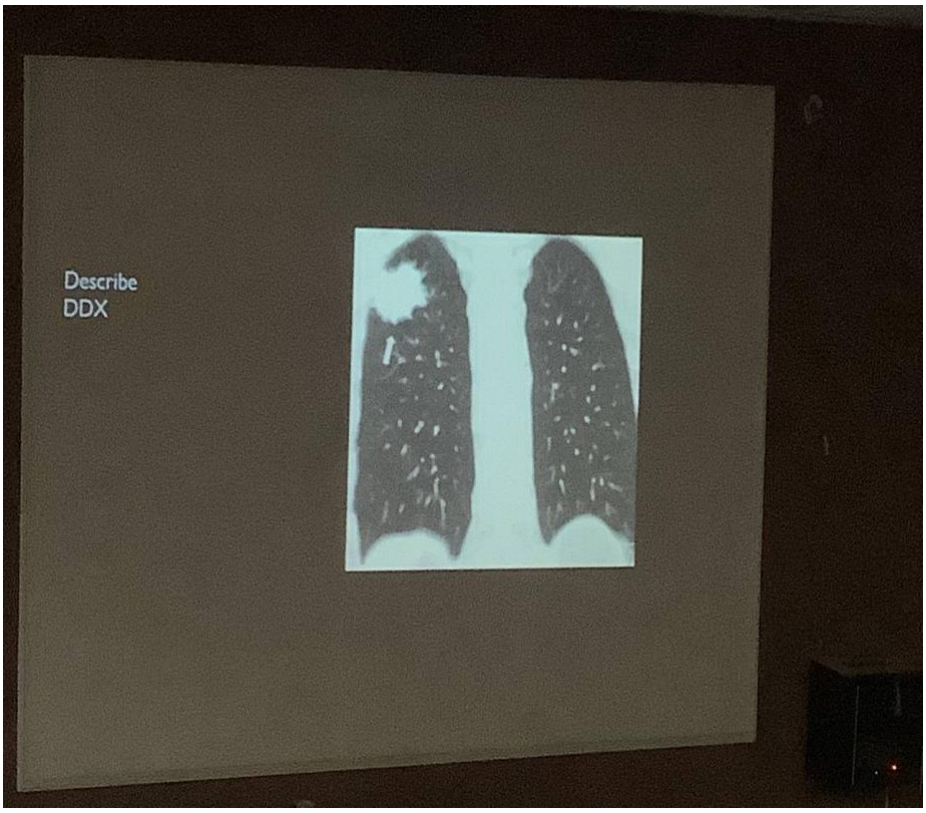
Quiz two

Q1/ describe the appearance of the anterior mediastinal mass on frontal and lateral chest X-Ray film.

Q2/Name the two main structures that share the 3 mediastinal compartments.

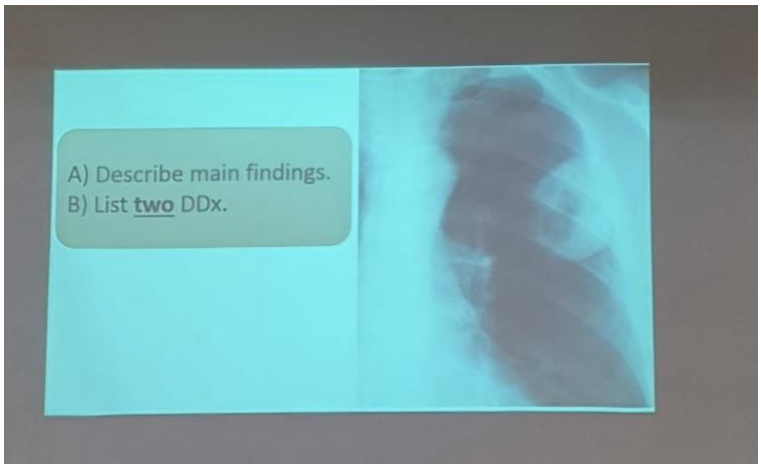
Q3/Small pneumothorax is the best on full inspiratory film (T or F).

Quiz three



Modality
Description
Ddx

Quiz four



Quiz five

